

International Journal of Medical and Pharmaceutical Case Reports

Volume 16, Issue 4, Page 80-86, 2023; Article no.IJMPCR.109916 ISSN: 2394-109X, NLM ID: 101648033

# Neurological Complications of COVID-19 Vaccination: A Case Report of Generalized Convulsive Status Epilepticus

# Machlusil Husna <sup>a++</sup>, Ria Damayanti <sup>a#</sup> and Priyo Atdisuramad <sup>b†\*</sup>

 <sup>a</sup> Division of Epilepsy, Department of Neurology, Faculty of Medicine, Universitas Brawijaya, Dr. Saiful Anwar General Hospital, Malang, Indonesia.
<sup>b</sup> Department of Neurology, Faculty of Medicine, Universitas Brawijaya, Dr. Saiful Anwar General Hospital, Malang, Indonesia.

# Authors' contributions

This work was carried out in collaboration among all authors. All authors read and approved the final manuscript.

#### Article Information

DOI: 10.9734/IJMPCR/2023/v16i4355

**Open Peer Review History:** 

This journal follows the Advanced Open Peer Review policy. Identity of the Reviewers, Editor(s) and additional Reviewers, peer review comments, different versions of the manuscript, comments of the editors, etc are available here: https://www.sdiarticle5.com/review-history/109916

Case Report

Received: 28/09/2023 Accepted: 05/12/2023 Published: 07/12/2023

# ABSTRACT

Generalized convulsive status epilepticus (GCSE) is a life-threatening condition characterized by prolonged seizure activity that affects both sides of the brain. Despite its high mortality rate, GCSE is a relatively rare complication of COVID-19 vaccination. In this case report, we presented a 28-year-old male with no known history of neuropsychiatric disorders who developed GCSE following

Int. J. Med. Pharm. Case Rep., vol. 16, no. 4, pp. 80-86, 2023

<sup>++</sup> MD, PhD, Neurology Specialist;

<sup>#</sup> MD, Neurology Specialist;

<sup>&</sup>lt;sup>†</sup> MD, Neurology Resident;

<sup>\*</sup>Corresponding author: E-mail: dr.priyoatdis@gmail.com;

the first dose of the mRNA COVID-19 vaccine. It is plausible that the COVID-19 vaccine played a role in the development of GCSE in this patient. This case report also provides brief review potential association between COVID-19 vaccination and GCSE. Enhanced post-vaccination monitoring protocols are essential for ensuring the safety of COVID-19 vaccination for patients with underlying medical conditions or those at heightened risk of neurological complications.

Keywords: Generalized Convulsive Status Epilepticus (GCSE); mRNA COVID-19 vaccine; COVID-19 vaccination.

# 1. INTRODUCTION

Generalized convulsive status epilepticus (GCSE) is а life-threatening neurological condition characterized by sustained generalized tonic-clonic seizures lasting longer than 5 minutes. It is a rare complication of COVID-19 infection and vaccination, with a high mortality rate [1]. The incidence of GCSE ranges from 1.29 to 73.7 per 100,000 people per year, accounting for up to 70% of all cases of status epilepticus worldwide The [2]. exact mechanism by which COVID-19 infection and vaccination may trigger GCSE is not yet fully understood. However, there are several possible explanations. One possibility is that the vaccine may lead to an autoimmune response that attacks the brain and causes inflammation [3]. Another possibility is that the vaccine may trigger an allergic reaction that leads to swelling of the brain and seizures [4].

Patients who experience GCSE should be immediately transported to the hospital for emergency treatment. Treatment for GCSE typically involves the use of antiseizure medications to stop the seizure activity [5]. The case report presented in this study describes a male patient who developed GCSE after receiving the mRNA COVID-19 vaccine. patient had no known history The of neurological disorders, suggesting that the vaccine may have played a role in the development of GCSE. This case report highlights the importance of awareness of the rare but serious possibility of GCSE following COVID-19 vaccination. In addition to the case report, we also provide a brief COVID-19 vaccinereview of the literature on related GCSE. It is important to be aware of the rare possibility of developing GCSE following vaccination, especially in patients with no underlying neurological disorders.

# 2. PRESENTATION OF CASE

A 28-year-old male with no known history of neuropsychiatric disorders presented to the hospital one day after receiving the mRNA COVID-19 vaccine with two episodes of generalized tonic-clonic seizures, each lasting 5 minutes. The seizures occurred 7 hours apart, and the patient was unconscious during the seizures but fully awake after them and between the two seizures before admission to the hospital. The patient had no history of neurological or psychiatric disorders, tobacco smoking, alcohol consumption, or illicit drug use. He was not taking any special medications, and his family history was unremarkable.

On arrival at the hospital, the patient was fully awake and alert, with a Glasgow Coma Scale score of E4V5M6. His vital signs were within normal limits, and his physical examination was unremarkable, with no focal neurological deficits noted. Laboratory results abnormalities showed leukocytosis, elevated renal function, elevated liver enzymes (Table 1).

The patient's electrocardiogram (ECG) and chest X-ray were normal. Brain magnetic resonance imaging (MRI) without contrast revealed a gyrus lesion in the left temporal lobe, bilateral frontotemporal lobe white matter lesions, and bilateral ethmoidal sinusitis (Fig. 1). Electroencephalography (EEG) showed normal findings (Fig. 2). The patient was diagnosed with GCSE, acute kidney injury (AKI) stage II due to prolonged fluid depletion, leukocytosis due to reactive changes, and elevated liver enzymes due to reactive changes. The patient was treated with a loading dose of phenytoin 900 mg in the emergency room and oral phenytoin thereafter for maintenance. The seizure resolved, and there were no focal neurological deficits found. The patient was discharged after the sixth day of hospitalization with oral phenytoin maintenance.

Parameters	Value	Normal Value	Unit
Complete Blood Count			
Hemoglobin	13	13.4-17.7	g/dL
Leukocyte	14.76	4.3-10.3	10 <sup>3</sup> /uL
Hematocrit	38.1	40-47	%
Thrombocyte	321	142-424	10 <sup>3</sup> /uL
Diff Counts			
Eosinophil	0.0	0-4	%
Basophil	0.1	0-1	%
Neutrophil	82,4	51-67	%
Lymphocyte	6.9	6.9	%
Monocyte	10.6	10.6	%
Hemostasis Test			
Plasma prothrombin time	10.3	9.4-11.3	second
Activated partial thromboplastin time	26.6	24.6-30.6	second
International Normalized Ratio	0.99	<1.5	
Fibrinogen	390.1	154.3-397.9	mg/dL
D-Dimer	1.46	<0.5	µg/mL
Liver Function Test			
Aspartate aminotransferase	75	0-40	U/L
Alanine aminotransferase	84	0-41	U/L
Renal Function Test			
Urea	42.7	16.6-48.5	mg/dL
Creatinine	3.09	<1.2	mg/dL
Inflammation Markers			
C-reactive protein	4.17	<0.3	mg/dL
Procalcitonin	3.41	<0.5	ng/dL
Serum Chemistry			
Sodium	134	136-145	mmol/L
Potassium	3.81	3.5-5.0	mmol/L
Chloride	112	98-106	mmol/L
Blood Glucose	118	<200	mg/dL

Table 1. Laboratory findings with normal value range

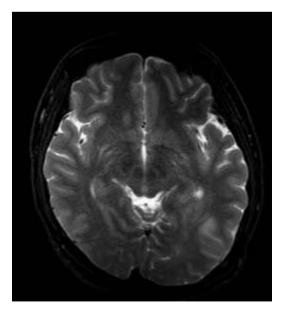

Fig. 1. Magnetic resonance imaging (MRI) revealed a hyperintense lesion on T2-weighted image in the left temporal lobe, suggestive of a post-ictal state

Husna et al.; Int. J. Med. Pharm. Case Rep., vol. 16, no. 4, pp. 80-86, 2023; Article no.IJMPCR.109916

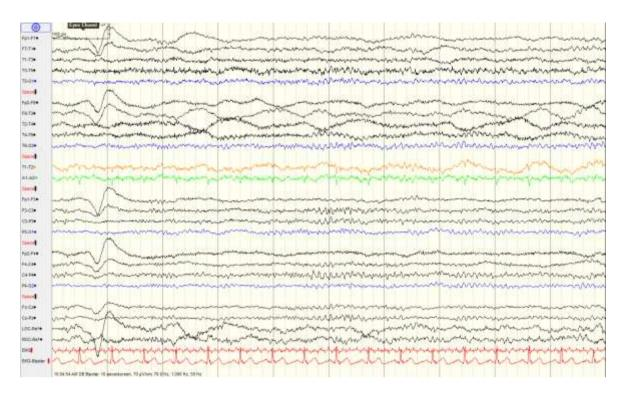

Fig. 2. The electroencephalogram (EEG) recording is normal. No epileptogenic activity was recorded

#### 3. DISCUSSION

GCSE is a life-threatening medical condition characterized by prolonged seizure activity that affects both sides of the brain. It is defined by the ILAE as a general seizure with a duration of 5 minutes or longer, or two or more general seizures without recovery of consciousness between them. GCSE can lead to serious complications, including neuronal death. neuronal injury, and alteration of neuronal networks. The patient in the case report presented with a generalized motor onset tonicclonic seizure, which is a type of seizure that begins with stiffening of the body followed by rhythmic jerking movements. This patient presented with a generalized motor onset tonic-clonic seizure, characterized by loss of consciousness and bilateral muscle stiffness followed by rhythmic jerking of the extremities [1]. The seizure lasted for 5 minutes, meeting the criteria for GCSE according to the International League Against Epilepsy (ILAE). In our patient, the absence of a drug abuse screening test is a potential confounder. However, the patient's history revealed no use of illicit drugs, smoking, or alcohol consumption. Additionally, the normal physical examination findings suggested no evidence of drug abuse.

Electroencephalography (EEG) is mandatory to exclude nonconvulsive seizures. Normal EEG result in this patient confirmed that status epilepticus has ended with no continuation of seizure activity. However, systemic review of EEG findings in patients with COVID-19 infection found that a high number of patients have abnormal background activity [6]. Limited data are available on the EEG findings in status epilepticus patients with COVID-19 vaccination reported findings have [7]. The varied from normal to nonconvulsive focal status epilepticus.

Neuroimaging is a valuable tool for identifying the underlying cause of seizures. In our patient, a head MRI without contrast revealed a gyriform lesion in the left temporal lobe with bilateral frontotemporal lobe white matter lesions, suggesting post-ictal resolution. Seizures are with high cellular associated alucose consumption that is not adequately supported by blood flow, resulting in reduced energy storage and failure of the sodium-potassium adenosine triphosphatase (ATP) pump. Excitotoxic effects from glutamate release lead to N-methyl-Daspartate (NMDA) receptor-mediated calcium and fluid influx into the cell, which can be visualized as restricted diffusion on MRI [8]. MRI findings in patients with status epilepticus

following COVID-19 vaccination have been unremarkable, while those with COVID-19 infection may exhibit encephalitis-like patterns that may be secondary to an inflammatory response rather than direct viral invasion [9].

The current evidence-based recommendation for seizure control in GCSE is to administer an intravenous loading dose of a longer-acting antiseizure drug (Grade 1B recommendation). This recommendation is based on the results of the Established Status Epilepticus Treatment Trial (ESETT), which showed that fosphenytoin, and levetiracetam valproate. are all equally effective for this purpose [10]. The recommended loading dose of phenytoin for GCSE is 20 mg/kg. If seizures persist after the loading dose, an additional 5-10 mg/kg of phenytoin can be administered 10 minutes later. up to a maximum cumulative dose of 30 mg/kg [11].

The exact mechanism by which COVID-19 vaccination triaaers GCSE is not fullv understood, but is thought to involve proinflammatory cytokines entering the brain and activating microglia and astrocytes, which can lead to seizures [12]. The recent association of GCSE with COVID-19 infection and vaccination has raised concerns about the underlying pathophysiological mechanisms of this potentially life-threatening condition. First hypothesis is that the virus or vaccine may trigger an autoimmune response that targets the brain, leading to inflammation and neuronal injury [13]. COVID-19 infection and vaccination-associated GCSE have showed the elevated levels of pro-inflammatory cytokines in their cerebrospinal fluid [14]. Second hypothesis is that the virus or vaccine may induce an allergic reaction that results in cerebral edema and seizures [15]. Some patients with COVID-19 infection and vaccination-associated GCSE have evidence of mast cell activation and eosinophil infiltration in their brain tissue [16]. Third, that COVID-19 infection and vaccination may increase the risk of GCSE by interacting other factors, such as underlying with neurological disorders or other infections [17]. Patients with COVID-19 vaccination-associated GCSE have a higher prevalence of epilepsy and other neurological disorders than the general population [18-20].

Vaccination-associated GCSE is a rare but potentially serious complication that should be recognized and monitored. While its occurrence

is infrequent, it's crucial to acknowledge the possibility of adverse events, including GCSE. Healthcare providers should remain vigilant in observing patients for signs and symptoms of GCSE, particularly following the first vaccine dose. In the interim, to mitigate potential risks and safeguard patient safety, implementing monitoring protocols is stricter advisable. especially for individuals with underlying medical conditions or those at an elevated risk of neurological complications. This could involve close surveillance during the post-vaccination period, prompt evaluation of any neurological symptoms that may arise, and timely diagnostic testing when necessary.

# 4. CONCLUSION

This case report is a valuable contribution to the literature on COVID-19 vaccine-related adversities. It highlights the importance of awareness of this rare but serious complication, even in patients with no prior history of neurological problems. Further research is needed to investigate the mechanism of dysfunction neuropathological underlying COVID-19 vaccine-related adversities and develop better strategies for prevention and treatment. The importance of implementing enhanced post-vaccination monitoring protocols for patients with underlying medical conditions or those at heightened risk of neurological complications is emphasized to ensure the safety of COVID-19 vaccination.

# CONSENT

Per international standard or university standard, patient(s) written consent has been collected and preserved by the author(s).

# ETHICAL APPROVAL

As per international standards or university standards written ethical approval has been collected and preserved by the author(s).

# **COMPETING INTERESTS**

Authors have declared that no competing interests exist.

# REFERENCES

1. Trinka E, Cock H, Hesdorffer D, et al. A definition and classification of status epilepticus–Report of the ILAE Task

Force on Classification of Status Epilepticus. Epilepsia. 2015;56(10):1515-1523.

 Leitinger M, Trinka E, Zimmermann G, Granbichler CA, Kobulashvili T, Siebert U. Epidemiology of status epilepticus in adults: Apples, pears, and oranges - A critical review. Epilepsy Behav. 2020;103 (Pt A):106720.

DOI:10.1016/j.yebeh.2019.106720

3. Jara LJ, Vera-Lastra O, Mahroum N, Pineda C, Shoenfeld Y. Autoimmune post-COVID vaccine syndromes: does the spectrum of autoimmune/inflammatory syndrome expand? Clin Rheumatol. 2022; 41(5):1603-1609.

DOI:10.1007/s10067-022-06149-4

- Arroliga ME. Dhanani 4. K. Arroliga AC, et al. Allergic reactions and adverse events associated administration mRNA-based with of vaccines. А health-care system experience. In: Allergy Asthma Proc.; 2021:395-399.
- 5. Grover EH, Nazzal Y, Hirsch LJ. Treatment of convulsive status epilepticus. Current treatment options in neurology. 2016;18:1-20.
- Antony AR, Haneef Z. Systematic review of EEG findings in 617 patients diagnosed with COVID-19. Seizure. 2020;83: 234-241.
- Fazlollahi A, Zahmatyar M, Shamekh A, et al. Electroencephalographic findings post-COVID-19 vaccination: A systematic review of case reports and case series. Reviews in Medical Virology. 2023: e2484.

DOI:10.1002/rmv.2484

Published online October 9.

- Majolo F, Silva GL da, Vieira L, et al. Neuropsychiatric disorders and COVID-19: what we know so far. Pharmaceuticals. 2021;14(9):933.
- 9. Guedj E, Morbelli S, Kaphan E, et al. From early limbic inflammation to long COVID sequelae. Brain. 2021;144(8):e65e65.
- Chamberlain JM, Kapur J, Shinnar S, et al. 10. Efficacy of levetiracetam, fosphenytoin, valproate established and for epilepticus status bv age group (ESETT): A double-blind, responsiveadaptive, randomised controlled

trial. The Lancet. 2020;395(10231):1217-1224.

11. Kapur J, Silbergleit R, Chamberlain J, Elm J. Study ProtOCOL Established Status Epilepticus Treatment Trial (ESETT); 2020.

> Available:https://deepblue.lib.umich.edu/bit stream/handle/2027.42/154124/Combined ?sequence=1

Accessed October 24, 2023

- 12. Farshi E. Cytokine storm response to COVID-19 vaccinations. J Cytokine Biol. 2020;5(1000125):2.
- Lee S, Muccilli A, Schneider R, Selchen D, Krysko KM. Acute central nervous system inflammation following COVID-19 vaccination: An observational cohort study. Mult Scler. 2023;29(4-5):595-605.

DOI:10.1177/13524585231154780

- 14. Hawerkamp HC, Dyer AH, Patil ND, et al. Characterisation of the pro-inflammatory cytokine signature in severe COVID-19. Frontiers in Immunology. 2023;14: 1170012.
- Shin HR, Kim B kyun, Lee ST, Kim A. Autoimmune encephalitis as an adverse event of COVID-19 vaccination. Journal of clinical neurology (Seoul, Korea). 2022;18(1):114.
- Audrey YEO, Benjamin K, Mandy LAU, Tan SR, Shijia C. Post COVID-19 vaccine deaths-Singapore's early experience. Forensic Science International. 2022;332: 111199.
- Beghi E, Feigin V, Caso V, Santalucia P, Logroscino G. COVID-19 infection and neurological complications: present findings and future predictions. Neuroepidemiology. 2020;54 (5):364-369.
- von Wrede R, Pukropski J, Moskau-Hartmann S, Surges R, Baumgartner T. COVID-19 vaccination in patients with epilepsy: First experiences in a German tertiary epilepsy center. Epilepsy & Behavior. 2021;122:108160.
- Massoud F, Ahmad SF, Hassan AM, Alexander KJ, Al–Hashel J, Arabi M. Safety and tolerability of the novel 2019 coronavirus disease (COVID-19) vaccines among people with epilepsy (PwE): A cross-sectional study. Seizure. 2021;92: 2-9.

Husna et al.; Int. J. Med. Pharm. Case Rep., vol. 16, no. 4, pp. 80-86, 2023; Article no.IJMPCR.109916

20. Romozzi M, Rollo E, Quintieri P, et al. Impact of COVID-19 vaccine on epilepsy in adult subjects: An Italian multicentric experience. Neurol Sci. 2022;43(8):4627-4634. DOI:10.1007/s10072-022-06100-0

© 2023 Husna et al.; This is an Open Access article distributed under the terms of the Creative Commons Attribution License (http://creativecommons.org/licenses/by/4.0), which permits unrestricted use, distribution, and reproduction in any medium, provided the original work is properly cited.

Peer-review history: The peer review history for this paper can be accessed here: https://www.sdiarticle5.com/review-history/109916